

CASE BASED REVIEWS

Kikuchi-Fujimoto – an enigmatic and rare disease: a report of 3 cases and brief review of the literature

Victor Lage J¹, Guerra AT¹, Costa F¹, Martins A¹, Correia P¹, Luís C¹

ABSTRACT

Kikuchi-Fujimoto disease (KFD) is a rare and benign condition mainly characterized by fever and lymphadenopathies. Although many studies have been carried out over time, its aetiology remains unclear, with infectious and autoimmune processes being hypothesized as the main causes. KFD is exceedingly uncommon in pediatric patients, making the diagnosis particularly challenging in this age group.

We report three cases of Kikuchi-Fujimoto disease. All patients were female and presented with fever and cervical lymphadenopathies. Extensive work up was performed, in order to rule out infectious, autoimmune and lymphoproliferative diseases. The diagnosis was established through lymph node excisional biopsy and histopathological examination. All patients were followed-up in a medical appointment, with one developing systemic lupus erythematosus (SLE).

Keywords: Kikuchi-Fujimoto; Lymphadenitis; Persistent fever; Systemic lupus erythematosus; paediatrics.

INTRODUCTION

Kikuchi-Fujimoto disease (KFD), also known as Histiocytic Necrotizing Lymphadenitis is a rare and benign condition, characterized by fever and lymphadenopathies. It is more frequent in females and young adults, with few cases described at paediatric age¹. Although its aetiology remains unclear, infectious and autoimmune processes are hypothesized as the main causes^{1,2}. The only reliable method of establishing diagnosis is through excisional lymph node biopsy (ELNB), since fine needle aspiration material is insufficient^{3,4}. The histological features may vary among individuals and over the course of the disease, and include focal areas of necrosis with fragmented apoptotic cells, prominent histiocytic infiltration surrounding the necrotic areas, and the presence of plasmacytoid monocytes³.

We report three cases of KFD in pediatric patients, underscoring the clinical and diagnostic peculiarities of this rare condition in children. All patients were adolescent, female and presented with fever and cervical lymphadenopathies. After extensive workup, the diagnosis was established through ELNB. One developed systemic lupus erythematosus (SLE) on follow-up.

¹ Department of Paediatrics, Hospital Professor Doutor Fernando Fonseca, Amadora, Portugal **Submitted:** 18/06/2024

Accepted: 24/08/2024

Correspondence to: Joana Victor Lage E-mail: jvclage@gmail.com

CASE REPORT

Case 1. Seventeen-year-old female with a 7-day history of fever, diarrhoea, fatigue/malaise, anorexia and weight loss of 4Kg in three weeks. Six months before she initiated pruritic papular lesions of the face, ears and upper limbs. At that time, she had mild pancytopenia and mild elevation of erythrocyte sedimentation rate (ESR). Family history was positive for SLE (father and aunt).

On presentation she had multiple hyperpigmented lesions on the face, ears and left upper limb (Figure 1). The cervical area revealed small, tender, bilateral enlarged lymph nodes (maximum 1,5cm), without inflammatory signs. The remaining systemic examination was normal. Initial laboratory data showed mild leukopenia and thrombocytopenia, raised ESR and transaminases.

There was a resolution of the gastrointestinal symptoms, although persistence of fever and fatigue. Fever worsened in the third week of hospitalization. Multiple painful inguinal lymphadenopathies emerged as well as inflammatory signs in the cervical area. Serial analytical evaluation showed worsening of inflammatory markers (ESR, d-dimmers, ferritin, lactate dehydrogenase), mild pancytopenia, decreased reticulocyte count, raised transaminases and cholestasis markers. Peripheral blood smear demonstrated reactive lymphocytes. Extensive infectious and autoimmune studies were negative, as well as myelogram and bone marrow biopsy (BMB). Abdominal ultrasound showed heterogeneous spleen due to multiple focal lesions. Computed tomography (CT) revealed marked lymphadenopathy

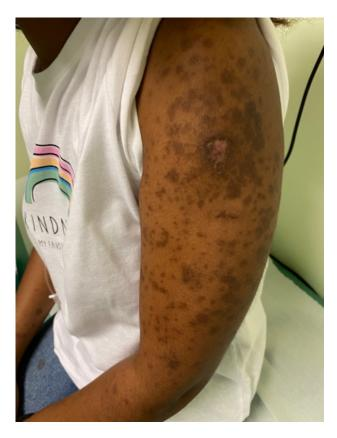

Figure 1. Hyperpigmented lesions of the left upper limb

in the submental, cervical and supraclavicular areas, and splenic heterogeneity, with small hypodense nodes. ELNB revealed loss of architecture, extensive necrosis and inflammatory infiltrate with numerous histiocytes, compatible with KFD.

After four weeks of hospitalization, there was a progressive resolution of symptomatology. No specific treatment was necessary and she was discharged after one month of hospitalization. She did not develop lymphadenopathy again. Six months after discharge, she was diagnosed with SLE and began treatment with hydroxychloroquine.

Case 2. Fourteen-year-old female presented with persistent unremitting fever and cervical lymphadenopathy for a 4-week period associated with anorexia, abdominal pain and weight loss of 5Kg. Three months prior admission she had travelled to Angola and maintained a regular contact with cats and dogs.

At initial examination, she was ill looking, poor nourished, with multiple, tender, painful and mobile adenopathies in the cervical, supraclavicular, axillary and inguinal areas. The remaining systemic examination was normal. Laboratory investigations revealed mild anemia, leukopenia and raised ESR.

Infectious aetiology was excluded, including tuber-

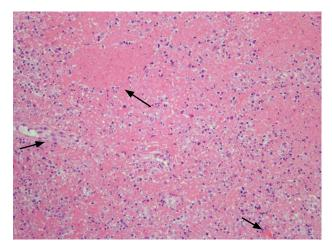

Figure 2. Histology of resected cervical lymph node (hematoxylin-eosin), with loss of architecture, with necrosis, extensive karyorrhectic debris and numerous histiocytes at the edge of the necrotic foci (hematoxylin-eosin 40x).

culosis, malaria, toxoplasmosis, toxocariasis, bartonellosis and ehrlichiosis (Table I). Anti-nuclear antibody (ANA) (1/160) and anti-Sm antibody were detected. Cervical/abdominal ultrasound and CT scan revealed multiple cervical and hepatic hilus lymphadenopathies with no evidence of necrosis. Myelogram and BMB were innocent.

Empiric antibiotic therapy was initiated, without improvement. ELNB showed loss of architecture, with necrosis, extensive karyorrhectic debris and numerous histiocytes at the edge of the necrotic foci (Figure 2).

Four days after biopsy, she became apyretic and there was a progressive recovery. No specific treatment was required and she was discharged 18 days after admission. She maintained follow-up, without evidence of relapse but with persistent positive autoantibodies.

Case 3. Twelve-year-old female with a 3-week history of progressive cervical and submandibular lymphadenopathies. She was previously treated with antibiotic without improvement.

She had multiple painful adenopathies of the cervical and submandibular area bilaterally (maximum 4cm), with inflammatory signs. She also presented smaller, painless, adenopathies in the axillar, epitrochlear and inguinal areas. The remaining systemic examination was normal. Initial laboratory data showed leukopenia, raised ESR and transaminases.

She initiated fever and was treated with antibiotic due to suspicion of bacterial adenitis, without improvement. Infectious workup and BMB were negative (Table I). Autoimmune study revealed positive ANA (1/320). Cervical CT scan showed adenopathies with suggestive areas of necrosis. Submandibular ELNB revealed

Variable	Case 1	Case 2	Case 3	
_aboratory data				
Haemoglobin (g/dL)	10-11,9	10,5	13	
NBC (/µL)	2900-3600	2400	2600	
Platelets (/µL)	113.000-130.000	173.000	160.000	
AST (UI/L)	162-306	51	250	
ALT (UI/L)	121-282	35	521	
Ferritin (ng/mL)	266-51638	-	-	
ESR (mm/h)	27-112	130	82 0,2	
CPR (mg/dL)	1,17-3	2,61		
nfectious work-up				
RSV / Influenza A/B	Negative	Negative	Negative	
SARS-CoV-2	Negative	_	_	
Epstein-Barr	Immune (IgM-IgG+)	Immune (IgM-IgG+)	Immune (IgM-IgG+)	
Cytomegalovirus	Immune (IgM-IgG+)	Immune (IgM-IgG+)	Negative	
319 Parvovirus	Negative	Negative	Negative	
Toxoplasma gondii	Negative	Negative	Negative	
HIV 1/2	Negative	Negative	Negative	
Hepatitis A antibody	Negative	Negative	Negative	
-lepatitis B panel	Negative	Negative	Negative	
Hepatitis C antibody	Negative	Negative	Negative	
Brucella	Negative	Negative	Negative	
Bartonella	Negative	Negative	Negative	
Coxiella	Negative	_	_	
_eishmania	Negative	Negative	_	
Leptospira	Negative	_	_	
QuantiFERON®	Negative	Negative	Negative	
Mantoux test	Anergy	2mm	3mm	
Plasmodium	_	Negative	_	
Toxocara	Negative	_	_	
Echinococcus	Negative	_	_	
Fasciola	Negative	_	_	
Coprocultures	Negative	Negative	Negative	
Virology faeces	Negative	Negative	Negative	
Blood cultures	Negative	Negative	Negative	
mmunology	regative	reguire	riegative	
Anti-nuclear antibody (ANA)	Negative	1/160 (fine granular pattern)	1/320 (speckled pattern)	
Anti-dsDNA antibody	Negative	Negative	Negative	
Anti-Sm antibody	Negative	POSITIVE	Negative	
Anti-SSA/SSB	Negative	Negative	Negative	
Anti-SSIVSSD	Negative	Negative	Negative	
Rheumatoid factor	Negative	Negative	Negative	
Lupus anticoagulant	POSITIVE	ivegative	inegative	
		Negativo	-	
Anti-neutrophil cytoplasmatic antibody (ANCA)	Negative Normal range	Negative Normal range	Normal range	
Complement C3	Normal range	Normal range	Normal range	
Complement C4	Normal range	Normal range	Normal range	
Complement CH50 mmunoglobulins	Normal range Normal range	Normal range Normal range	Normal range Normal range	

ALT - Alanine transaminase; AST - Aspartate transaminase; CPR - C-reactive protein; ESR - Erythrocyte sedimentation rate; HIV - Human immunodeficiency virus; RSV - Respiratory syncytial virus; WBC - White blood cells. "–" means it was not performed

atients (no)	Age (years) / Sex	Presentation	Duration of fever (days)	Treatment	Recurrence	Autoimmune disease	Authors
1	12 / M	Fever, cervical lymphadenopathies, skin rash, GI symptoms	21	AB; CH	Yes	No	Al Mosawi et al
2	13 / F	Fever, cervical lymphadenopathies, GI symptoms	60	СН	Yes	No	Al Mosawi et al
3	10 / M	Fever, cervical lymphadenopathies	60	C, CH	No	No	Al Mosawi et al
4	4 / F	Fever, cervical lymphadenopathies	90	AB, CH	No	No	Al Mosawi et al
5	9 / F	Fever, cervical lymphadenopathies, skin rash, GI symptoms	30	AB	No	No	Al Mosawi et al
6	9 / M	Fever, cervical lymphadenopathies, skin rash, GI symptoms	14	СН	No	No	Al Mosawi et al
7	10 / M	Fever, cervical lymphadenopathies	2	None	No	No	Al Mosawi et al
8	9 / M	Fever, cervical lymphadenopathies, GI symptoms	10	СН	No	No	Al Mosawi et al
9	11/F	Fever, cervical lymphadenopathies, skin rash	14	СН	No	No	Al Mosawi et al
10	9 / M	Fever, cervical lymphadenopathies, GI symptoms	14	AB	No	No	Al Mosawi et al
11	12 / F	Fever, cervical lymphadenopathies	10	AB	No	No	Al Mosawi et al
12	12 / M	Fever, cervical lymphadenopathies, GI symptoms, skin rash	15	None	Yes	No	Lelii et al ²
13	16 / F	Fever, cervical, inguinal and axillary lymphadenopathies, fatigue, syncope, HLH	28	AB, C	No	No	Lelii et al ³
14	Teenage / M	Fever, abdominal lymphadenopathies, GI symptoms, hepato-splenomegaly	21	AB, C	No	No	Vijayaraghavar et al ³
15	13 / M	Fever, cervical lymphadenopathies, GI symptoms, weight loss	28	AB	No	No	Al Ghadeer et a
16	11/M	Cervical lymphadenopathies	-	None	No	No	Singh et al ⁵
17	10 / F	Fever, cervical lymphadenopathies, skin rash, oral ulcers	7	AB, C, CH	No	SEL	Danai et al ⁶
18	7 / M	Fever, cervical lymphadenopathies, skin rash, polyarthritis	15	С	No	No	Bernardo et al ⁷
19	7 / M	GI symptoms and abdominal lymphadenopathies	-	С	No	No	Miller et al ⁸
20	17/F	Fever, cervical and supraclavicular lymphadenopathies, skin rash	5	AB, C	No	Autoimmune thyroiditis	Go et al ⁹
21	7 / F	Fever, cervical lymphadenopathies, skin rash	15	AB	No	No	Saito et al ¹⁰
22	1 / M	Fever, axillary lymphadenopathies, skin rash	30	AB	No	No	Inamo Y ¹¹

authorship of each case. AB – antibiotics; C – corticosteroids; CH – chloroquine; HLH – hemophagocytic lymphohistiocytosis; F – female; M – male

extensive infiltrate of B-lymphocytes, with necrotic foci and karyorrhexis.

The patient recovered uneventfully, with total resolution on the sixth week of disease. She did not recur.

DISCUSSION

Despite rare, KFD has been described worldwide, with few pediatric cases (Table II)¹⁻¹¹. Typical cases occur in females, as seen in this report.

Its aetiology remains unclear. Infections, namely viruses, have been proposed due to its similar presentation and benign course. Numerous viruses have been hypothesized, however none has proven a causative link and the incidence of these viruses in patients with KFD is similar to controls^{2,12}. In our patients, no infectious cases were identified. A second hypothesis is that KFD may represent a self-limiting T-cell-mediated immune response, triggered by one or more agents in genetically susceptible patients. In fact, KFD shares common features with autoimmune disorders, namely SLE, such as clinical presentation and higher prevalence in females. Although most KFD patients have negative autoimmune study, it is described an association with SLE, that may present before, simultaneously or after KFD^{13,14}. Our first patient subsequently developed SLE, which demonstrates the importance of maintaining follow-up. Additionally, the second patient had positive ANA and anti-Sm antibodies, despite not meeting the criteria for the diagnosis of SLE. Since anti-Sm are very specific for SLE, in this particular case, it is essential to continue close follow-up¹⁵.

The onset of the disease might be acute or subacute. Fever and lymphoadenopathies are the commonest manifestations^{3,12}. Fever can range from 1 to 7 weeks duration. Almost all patients present cervical lymph-adenopathies and less frequently in other locations, with generalized lymphadenopathies being rare. The lymph nodes are usually painful, tender and small (<3cm). Other less frequent symptoms include weight loss, night sweats, fatigue/malaise, splenomegaly/hep-atomegaly (<5%) and rash (30%). Cutaneous lesions usually present on the face or upper body, as in our first patient, and include erythematous papules, plaques, nodules, indurated lesions and ulcers^{3,16}.

KFD may be associated with multiple non-specific laboratory changes such as cytopenias, namely mild anaemia and leukopenia (20-58%), elevated inflammatory markers, lactate dehydrogenase and aminotransferases^{12,13}. Rarely, leucocytosis may be present (2-5%). As seen in first case, pancytopenia can also be present.

A correct diagnosis is of upmost importance since differential diagnosis encompasses multiple pathologies, including infectious, autoimmune and lymphoproliferative disorders^{16,17}. According to one study, approximately 30% of KFD cases were misdiagnosed as lymphoma¹⁶. Given the rarity, and sometimes exuberant presentation of KFD, it is important to raise awareness for this disease.

KFD is usually benign and self-limited. Treatment mainly involves supportive measures, although in severe cases or relapsing disease it can be considered the use of corticosteroids. Symptoms usually resolve spontaneously within 4 months, although recurrence has been reported in rare cases (3-4%)^{17,18}. Given the favorable evolution, none of our patients required specific treatment.

In conclusion, KFD presents challenges related to its unclear etiology, extensive differential diagnosis and the need for long-term follow-up. More research is required to understand the underlying causes, improve diagnostic accuracy and clarify a potential association with SLE.

REFERENCES

- Al Mosawi Z, Ebrahim B, Baik S, Madan W, Aljufairi E. Kikuchi-Fujimoto Disease: Eleven Pediatric Cases and Literature Review. Archives of Reumatology 2020;35(2):303-307 <u>https://doi.org/10.46497/ArchRheumatol.2020.7646</u>
- Lelii M, Senatore L, Amodeo I et al. Kikuchi-Fujimoto disease in children: two case reports and a review of the literature. Italian Journal of Pediatrics 2018 Jul 18;44(1) <u>https://doi.org/10.1186/s13052-018-0522-9</u>
- Vijayaraghavan R, Chandrashekar R, Saraswathi A, Belagavi CS. Kikuchi-Fujimoto's disease: involving mesenteric nodes: a report and review of literature. BMJ Case Reports 2011 Dec 1;2011:bcr1020114945-5 https://doi.org/10.1136/bcr.10.2011.4945
- Al Ghadeer HA, AlKadhem SM, AlMajed MS, AlAmer HM, Al-Habeeb JA, Alomran SH et al. Kikuchi-Fujimoto Disease Following COVID-19. Cureus 2022 <u>https://doi.org/10.7759/cureus.21049</u>
- Singh JM, Shermetaro CB. Kikuchi-Fujimoto Disease in Michigan: A Rare Case Report and Review of the Literature. Clinical Medicine Insights: Ear, Nose and Throat 2019 Jan 12;117955061982868 <u>https://doi.org/10.1177/1179550619828680</u>
- Danai MM, Kaye SP, Gong R, McKnight H. A Rare Pediatric Case of Persistent Kikuchi-Fujimoto Disease and Underlying Systemic Lupus Erythematosus. Journal of Clinical Rheumatology 2020;27(3), e111-e112 https://doi.org/10.1097/RHU.00000000001287
- Bernardo M, Lança A, Quadros C, Gonçalo MJ, Reis PC. Kikuchi-Fujimoto Disease - a case report of a paediatric patient. ARP Rheumatology 2022;1:87-92
- Miller T, Rogerson T, Kim C, Cord-Udy C. First case of paediatric abdominal Kikuchi-Fujimoto disease in Australia. Journal of Paediatrics and Child Health 2021;58(4), 724-726 https://doi.org/10.1111/jpc.15653
- Go EJ, Jung YJ, Han SB, Suh BK, Kang JH. A case of Kikuchi-Fujimoto disease with autoimmune thyroiditis. Korean Journal of Pediatrics 2012;55(11), 445 <u>https://doi.org/10.3345/kjp.2012.55.11.445</u>
- Saito Y, Suwa Y, Kaneko Y, Tsujiwaki M, Odagawa Y. Kikuchi-Fujimoto Disease Following COVID-19 Infection in a 7-year-old girl: A case report and literature review. Cureus 2022

https://doi.org/10.7759/cureus.26540

- Inamo Y. The Difficulty of Diagnosing Kikuchi-Fujimoto Disease in Infants and Children Under Six Years Old: Case Report and Literature Review. Cureus 2020 https://doi.org/10.7759/cureus.7383
- Luis C, Pita AM, Brito MJ, Cuesta L, Dias A, Machado MC. Doença de Kikuchi. Portuguese Journal of Pediatrics 2008 Apr 14; 39(6):240-2
- Hutchinson CB, Wang E. Kikuchi-Fujimoto Disease. Archives of Pathology & Laboratory Medicine 2010 Feb 1;134(2):289-93 https://doi.org/10.5858/134.2.289
- 14. Moyer A, Hanafi M, Scordino T, Bronze M. Kikuchi-Fujimoto Disease: An Atypical Presentation of a Rare Disease. Cureus 2019 Feb 1;11(2) https://doi.org/10.7759/cureus.3999
- Van Beers J, Schreurs M. Anti-Sm antibodies in the classification criteria of systemic lupus erythematosus. Journal of Translational Autoimmunity 2022 Apr;100155 https://doi.org/10.1016/j.jtauto.2022.100155
- Lahma J, Arkoubi Z, Hejjouji R et al. About a rare disease misdiagnosed as malignant lymphoma or tuberculosis: Kikuchi-Fujimoto's disease. The Pan African Medical Journal 2018 Jan 1;31 https://doi.org/10.11604/pamj.2018.31.77.16569
- Jamal AB. Kikuchi Fujimoto Disease. Clinical Medicine Insights: Arthritis and Musculoskeletal Disorders 2012 Jan 5;5 <u>https://doi.org/10.4137/CMAMD.S9895</u>
- Bosch X, Guilabert A. Kikuchi-Fujimoto disease. Orphanet Journal of Rare Diseases 2006 May 3;1(1) https://doi.org/10.1186/1750-1172-1-18

- 17. Lamy T and TP Loughran Jr. Clinical features of large granular lymphocyte leukemia. Semin Hematol, 2003. 40(3): 185-95. https://doi.org/10.1016/S0037-1963(03)00133-1
- Magnano L, Rivero A, and Matutes E, Large Granular Lymphocytic Leukemia: Current State of Diagnosis, Pathogenesis and Treatment. Curr Oncol Rep, 2022. 24(5): 633-644. <u>https://doi.org/10.1007/s11912-021-01159-y</u>
- 19. Cooper N and Arnold DM. The effect of rituximab on humoral and cell mediated immunity and infection in the treatment of autoimmune diseases. Br J Haematol, 2010. 149(1): 3-13. https://doi.org/10.1111/j.1365-2141.2010.08076.x